

FIG 1

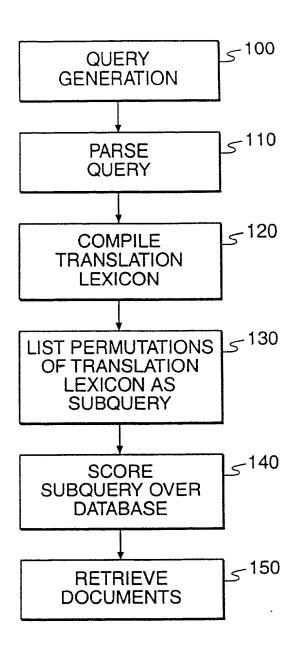

FIG 2

```
# 1
\#
BW REPORT #22:
\#
\!
-1 (PA VIEW) () T
-1 (IS) () V
-1 (CÓMPARED) () V
-1 (TO) () P
-1 (PRÉVÌÓUS EXAMINATION) () T
-1 (DATED) () V
-1 (10 22 91) () X
\$
-1 (SURGICAL CLIP) () T
-1 (ARE) () V
-1 (AGAIN) () A
-1 (SEEN) () V
-1 (ALONG) () P
-1 (RIGHT MEDIASTINUM) () T
-1 (AND) () C
-1 (RIGHT HILAR REGION) () T
\$
-1 (ARE) () V
-1 (NEW SURGICAL CLIP) () T
-1 (IN) () P
-1 (DISTRIBUTION) () T
-1 (OF) () P
-1 (CIŔCÚMFLEX ARTERY) () T
-1 (AS WELL AS) () C
-1 (4 INTACT STERNOTOMY WIRE) () T
1$
-1 (IS) () V
-1 (PÉRSISTENT INCREASED RIGHT PARAMEDIASTINAL OPACITY) () T
-1 (POSSIBLY) () A
-1 (RELATED) ( ) V
-1 (TO) () P
-1 (PRÉVIOUS RADIATION THERAPY) () T
\$
-1 (NEW PLATE LIKE OPACITY) () T
-1 (ARE) () V
-1 (SEEN) () V
```

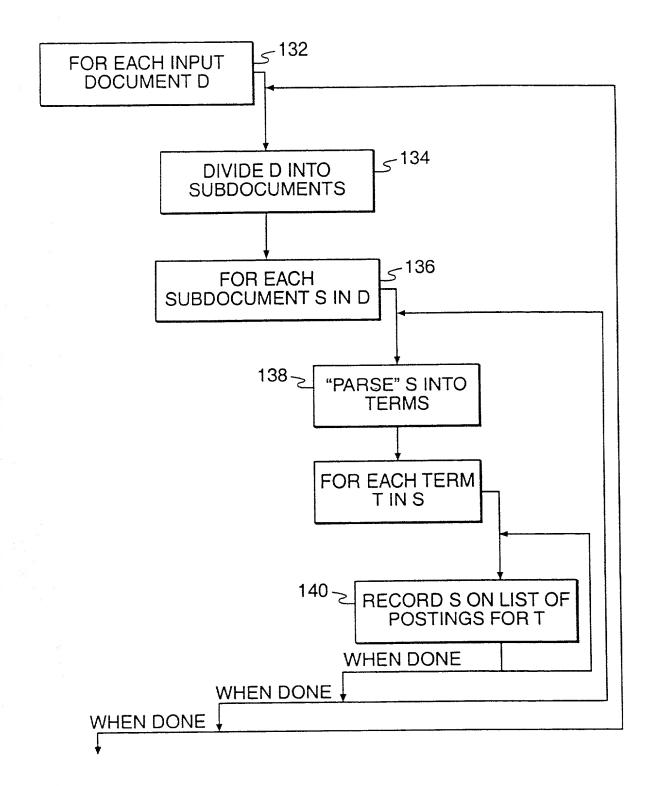

FIG 4



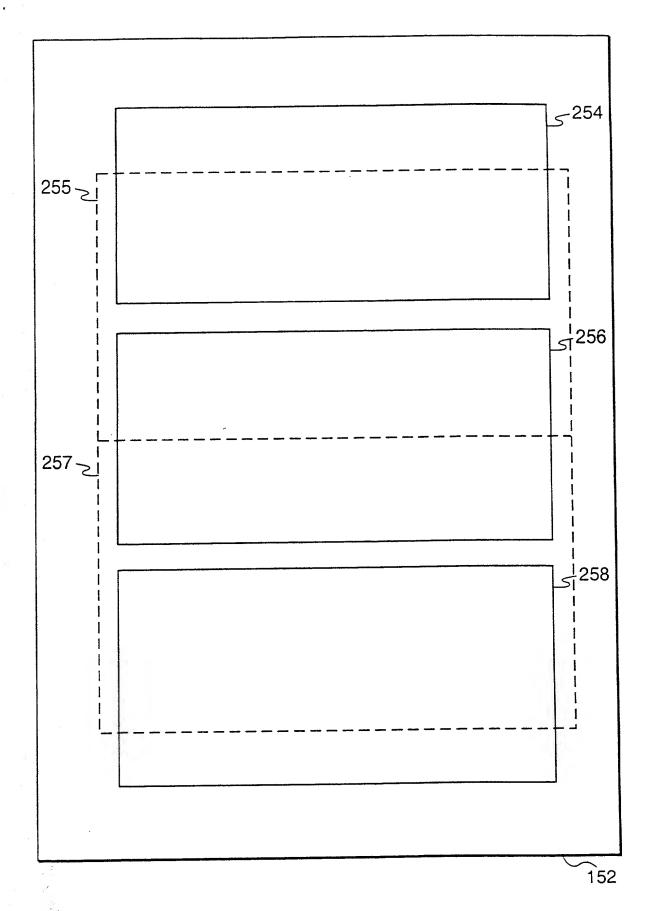

FIG 5

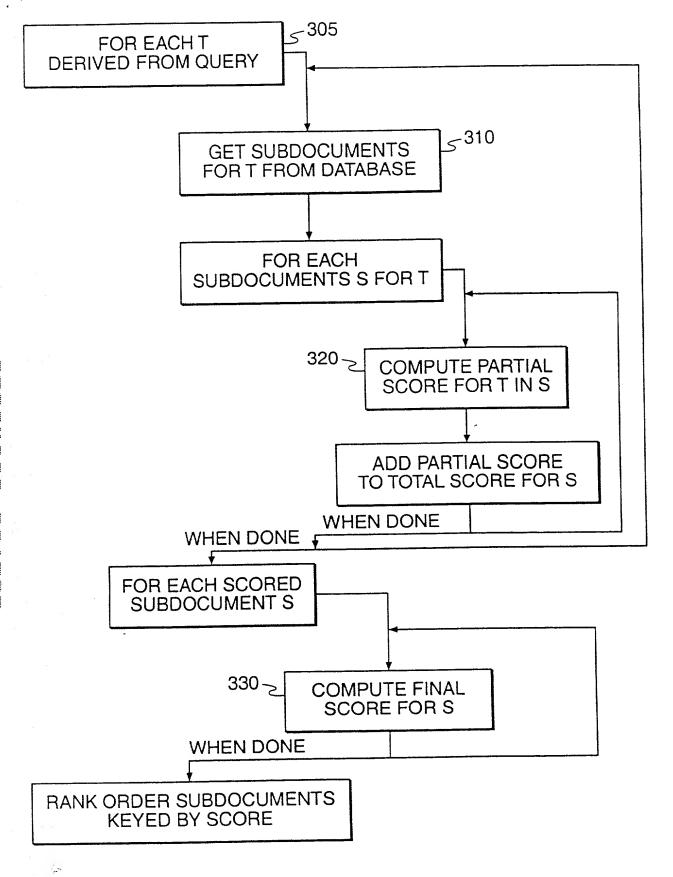

FIG 6

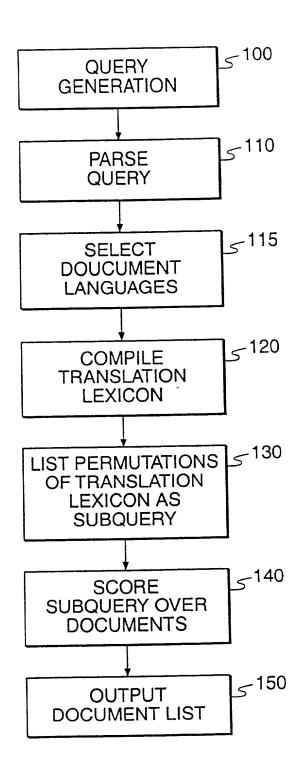

FIG 7